



Figure 2

Image ID: 64107

Authors: Dilek Keskin

Category: Laboratory Hematology > Basic cell morphology > Morphologic variants of white blood cells > Phagocytosed material

Description:

Figure 2 has a neutrophil phagocytosing cryoglobulin in a patient with cryoglobulinemic vasculitis. This is how cytoplasmic vacuolization can be seen in the presence of toxic granulation. But, these phagosomes are larger than simple vacuoles. In this figure, phagosomes are seen in white. May-Grünwald Giemsa stain, 100x magnification.



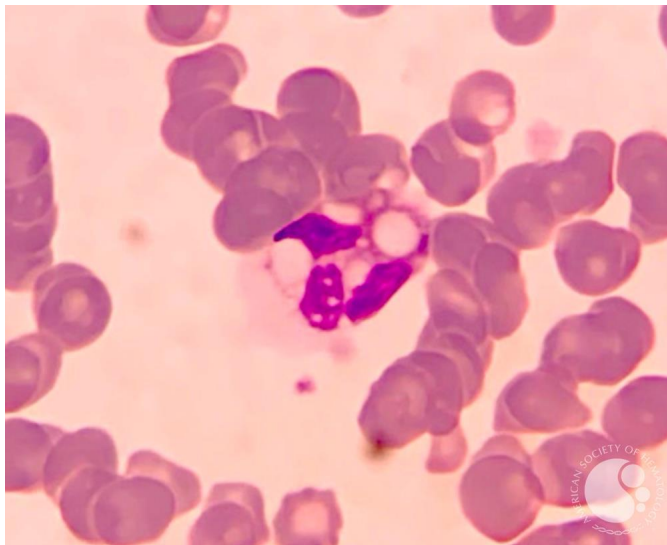

Copyright © 2026 American Society of Hematology. Copyright restrictions may apply.