



ASH Image Bank™

Cold agglutinin disease with LPL

Image ID: 63572

Authors: Ke Xu, MD

Category: Red Cell: Hemolytic Anemia (HA) > Autoimmune Hemolytic Anemias > Cold-active antibodies > Cold agglutinin disease (CAD) > Secondary CAD > Lymphoproliferative diseases

Description:

The blood film of a patient with cold agglutinin disease secondary to lymphoplasmacytic lymphoma showing red cell agglutination and two lymphoplasmacytoid lymphocytes.



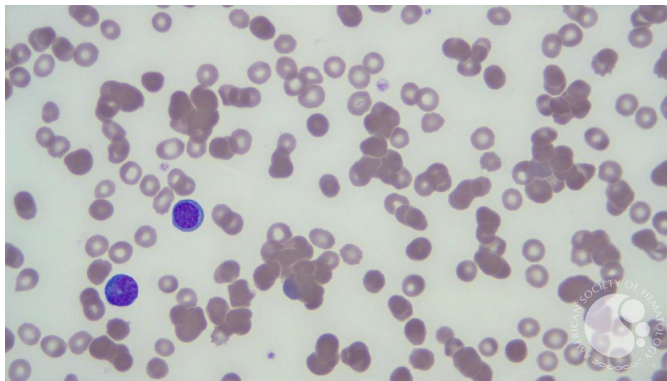

Copyright © 2026 American Society of Hematology. Copyright restrictions may apply.

