



# ASH Image Bank™

## MDS-RS

**Image ID:** 61624

**Authors:** Girish Venkataraman, MD, MBBS

**Category:** Myeloid Neoplasms and acute leukemia (WHO 2016) > Myelodysplastic Syndromes (MDS) > MDS with Ring Sideroblasts (MDS-RS) > MDS-RS and single lineage dysplasia

### **Description:**

See reference case of MDS with ring sideroblasts for details of image and case.



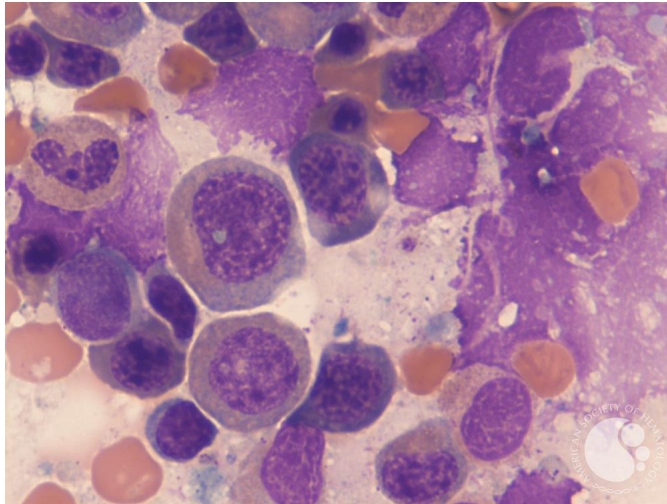

Copyright © 2026 American Society of Hematology. Copyright restrictions may apply.

