



Reactive lymphocyte

Image ID: 60513

Authors: Teresa Scordino MD

Category: **Morphologic variants of normal cells** > Morphologic variants of white blood cells > Abnormal lymphocytes > Reactive lymphocyte

Description:

Reactive lymphocytes show a range of morphologic features. Reactive lymphocytes with immunoblast-like morphology are large cells with high nuclear-cytoplasmic ratios, condensed chromatin, and deeply basophilic cytoplasm. Another type of reactive lymphocyte has less condensed chromatin and abundant, pale blue cytoplasm that may appear to "hug" adjacent red blood cells. These cells are also called Downey type II cells. They can be seen in a variety of conditions, but are often increased in infectious mononucleosis due to EBV infection.



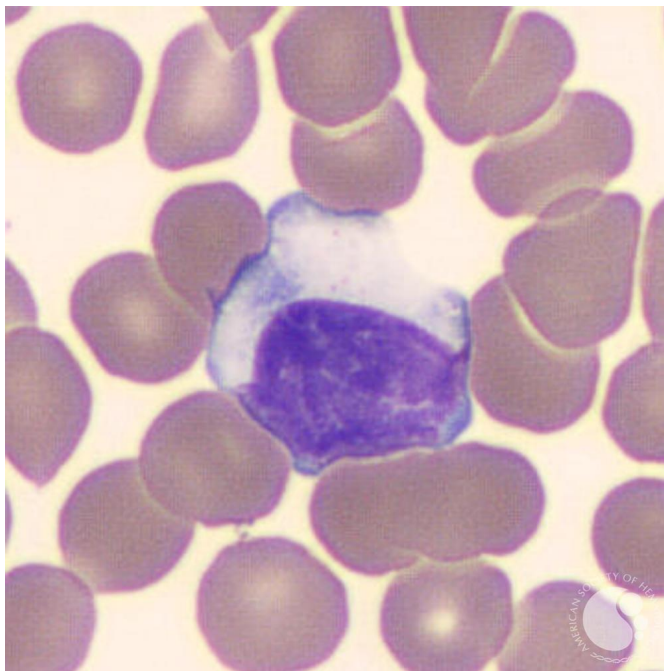

Copyright © 2026 American Society of Hematology. Copyright restrictions may apply.