



ASH Image Bank™

Pelger-Huet Anomoly - 2.

Image ID: 2695

Authors: John Lazarchick

Category: Laboratory Hematology > Basic cell morphology > Morphologic variants of white blood cells > Hyposegmented neutrophil > True Pelger Huet

Description: The neutrophils in this view show mature nuclei with coarse clumped chromatin but no segmentation or are only minimally indented.



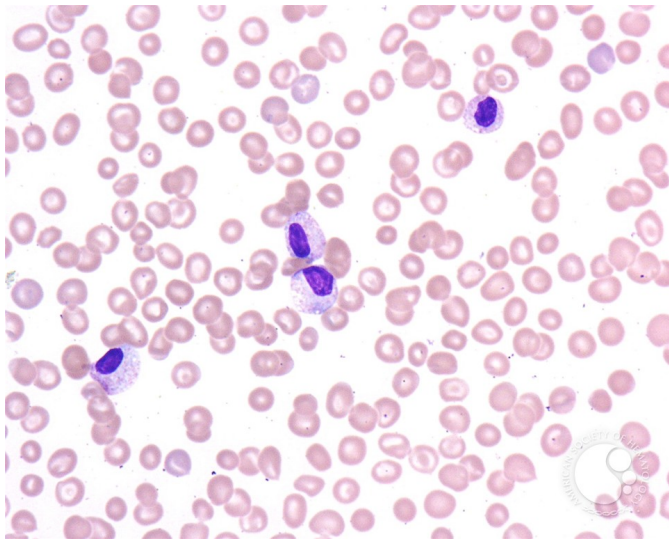

Copyright © 2026 American Society of Hematology. Copyright restrictions may apply.

