



# ASH Image Bank™

## Parvovirus Inclusions - 1.

**Image ID:** 2607

**Authors:** John Lazarchick

**Category:** Underproduction Anemias > Pure Red Cell Aplasia

**Description:** Bone marrow aspirate in a patient with AIDS who had severe anemia. Marked erythroid hyperplasia is evident with multiple erythroblasts present. Nuclear inclusions are readily evident in the erythroblast in the upper right corner.



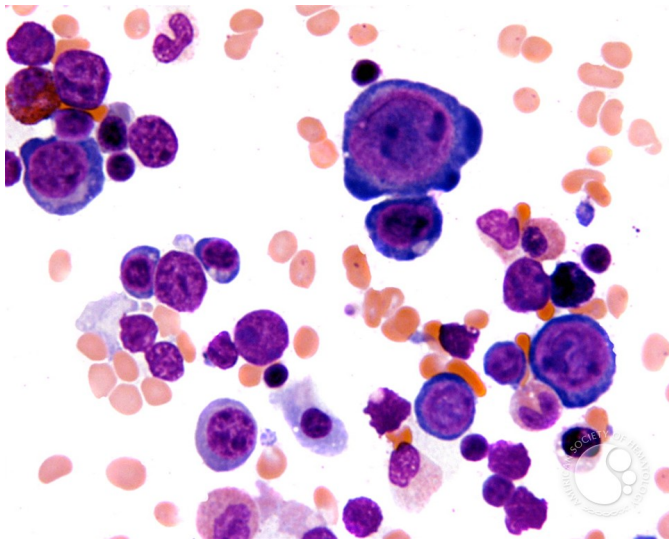

Copyright © 2026 American Society of Hematology. Copyright restrictions may apply.

