



ASH Image Bank™

Ehrlichiosis - 1.

Image ID: 1816

Authors: Peter Maslak; Lisa Southern;

Category: Infectious Disease > Bacteria > Ehrlichia

Description: Characteristic intracytoplasmic inclusions (arrow) seen in a granulocyte of a patient infected with ehrlichia.



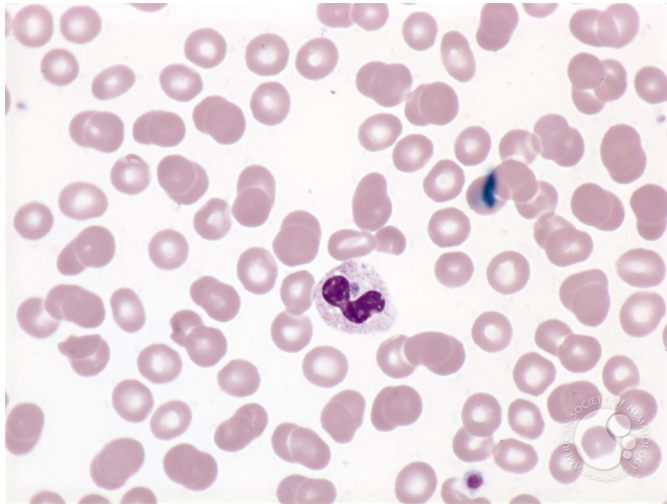

Copyright © 2026 American Society of Hematology. Copyright restrictions may apply.

