



ASH Image Bank™

Monocyte - 1.

Image ID: 1662

Authors: Peter Maslak

Category: Laboratory Hematology > Basic cell morphology > Morphologic variants of white blood cells

Description: Circulating monocyte is lightly basophilic with a lobulated nucleus (MacNeal Tetrachrome 1000x)



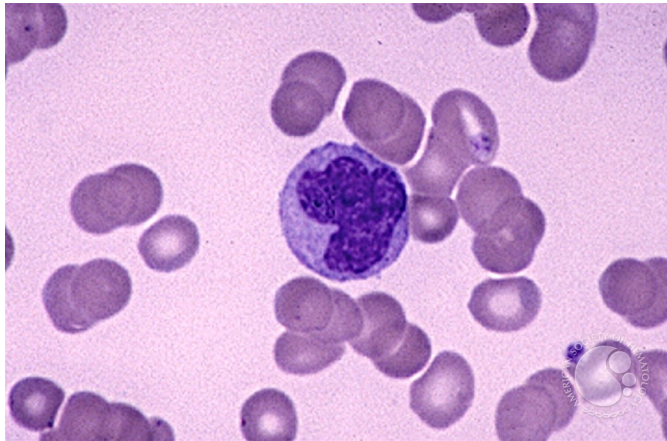

Copyright © 2026 American Society of Hematology. Copyright restrictions may apply.

